## Patient 1

Before  
12/21/2021



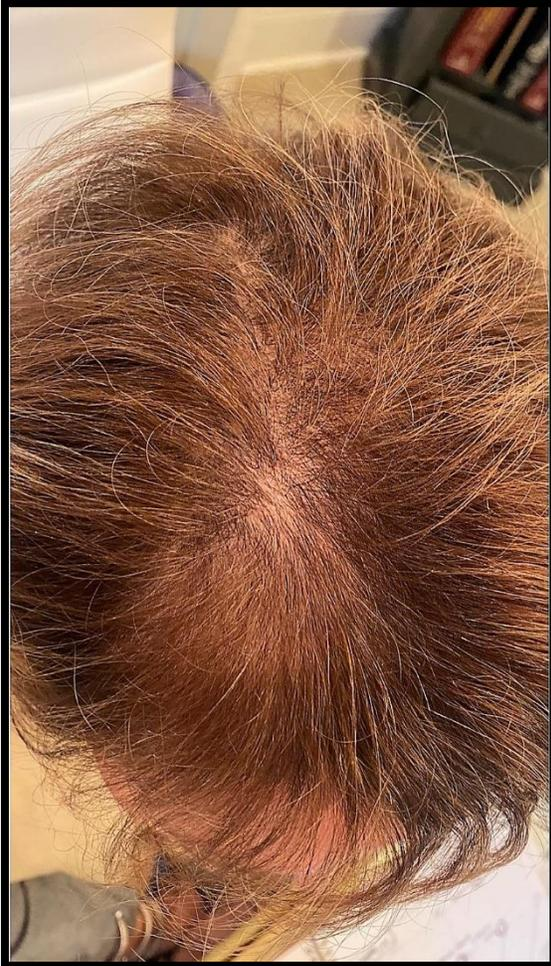

8 Weeks After 2 Vitti-Pure Sessions  
02/23/2022



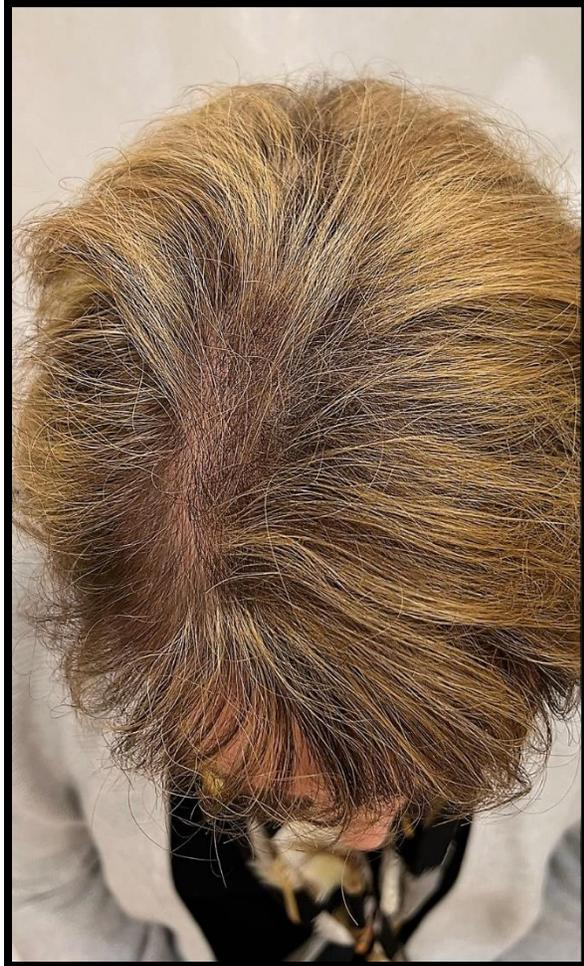

### Patient Bio

- Age: 74
- Sex: Female
- Race: Caucasian
- Diagnosis: Acute Telogen Effluvium
- Prognosis: Covid-19

#### Additional Information:

- Patient has had BHRT Pellets and Thyroid medication since 2016, and throughout Vitti-Pure protocol

## Patient 2

Before  
12/21/2021



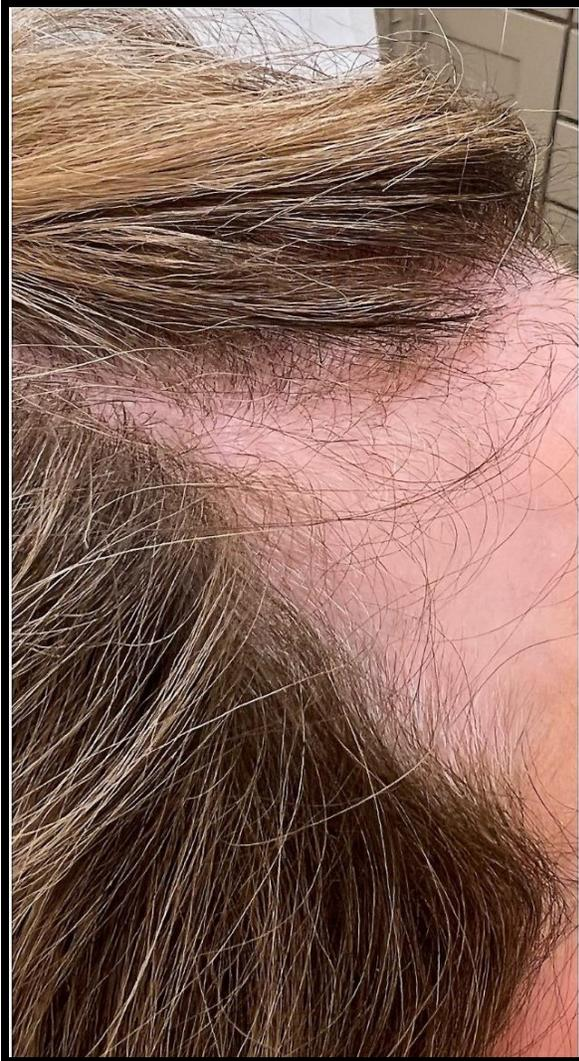

4 Weeks After 1 Vitti-Pure Sessions  
01/25/2022



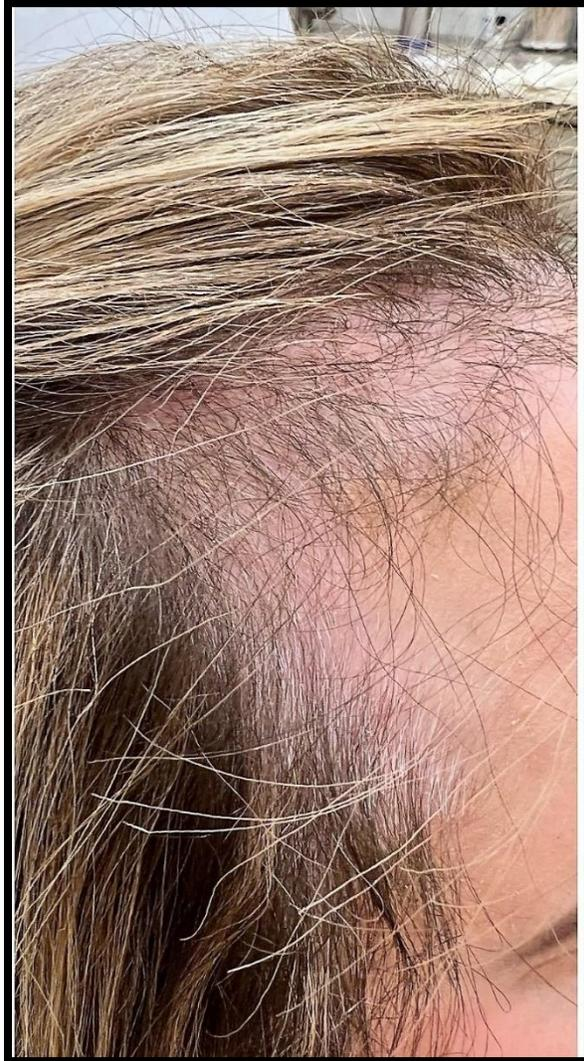

### Patient Bio

- Age: 58
- Sex: Female
- Race: Caucasian
- Diagnosis: Acute Telogen Effluvium
- Prognosis: Covid-19

#### Additional Information:

- Patient has had BHRT since 2017, and throughout Vitti-Pure protocol

## Patient 3

Before  
12/27/2021



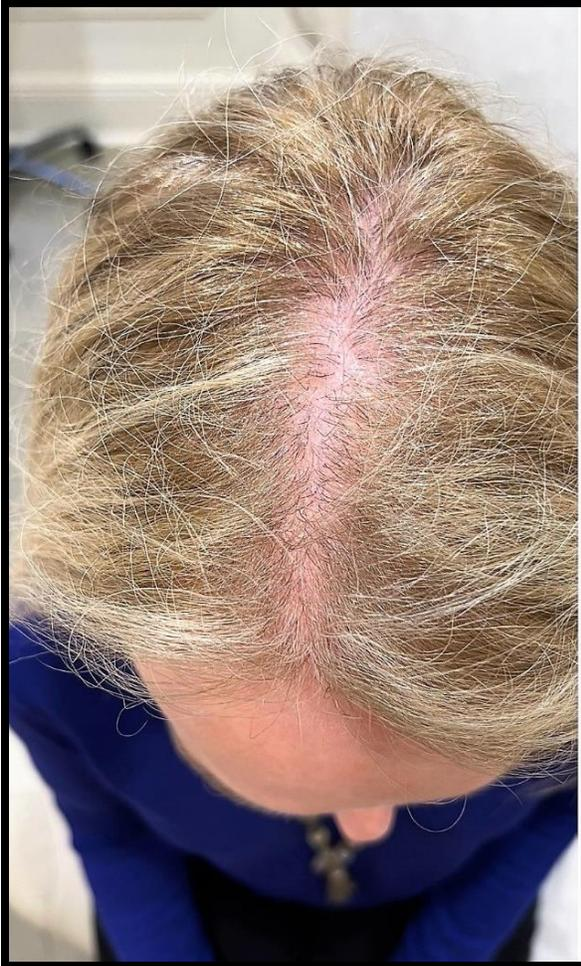

5 Weeks After 2 Vitti-Pure Sessions  
01/31/2022



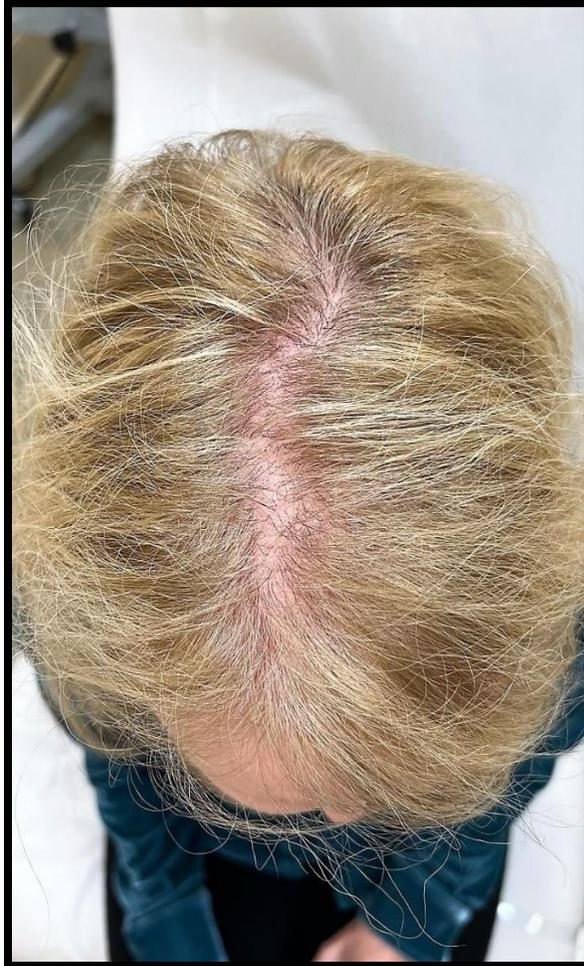

### Patient Bio

- Age: 69
- Sex: Female
- Race: Caucasian
- Diagnosis: Acute Telogen Effluvium

#### Additional Information:

- Previously received standard PRP protocol 3 times throughout 2019 with minimal results
- Failed intralesional Kenalog 3 times throughout 2021 with marginal improvement
- Taking Estratest for HRT post hysterectomy and throughout Vitti-Pure protocols

## Patient 4

Before  
12/07/2021



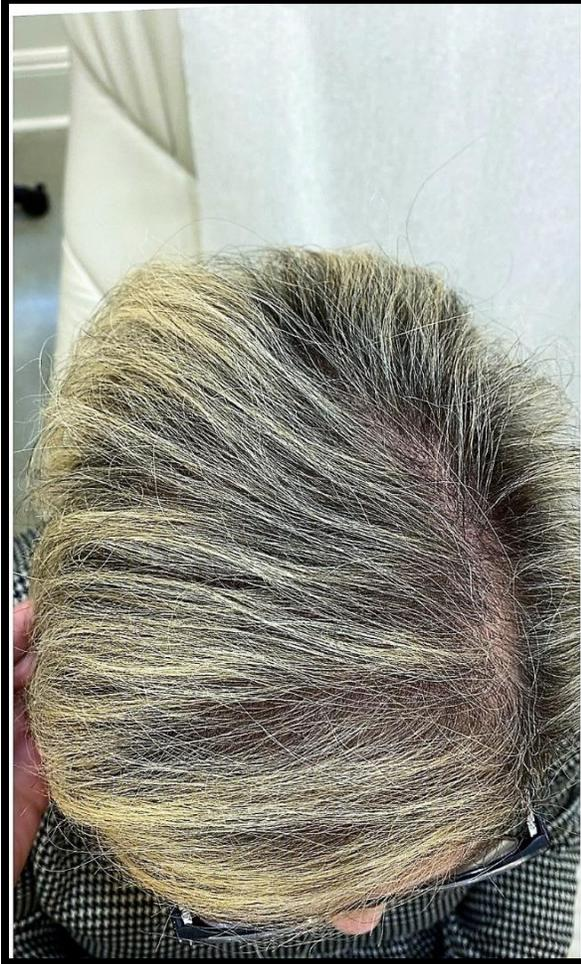

8 Weeks After 2 Vitti-Pure Sessions  
01/31/2022



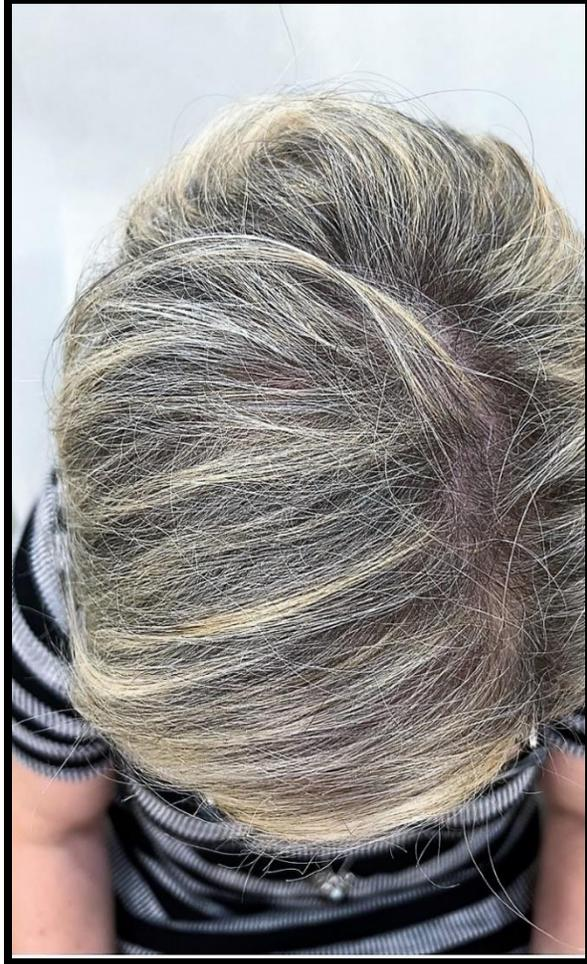

### Patient Bio

- Age: 52
- Sex: Female
- Race: Caucasian
- Diagnosis: Female Pattern Baldness

#### Additional Information:

- Previously received standard PRP protocol twice in 2020 with minimal results, after experiencing slow and gradual hair loss over the last 10 years
- Patient was on HTN, cholesterol meds, and Prozac throughout Vitti-Pure protocols

## Patient 5

**Before**  
**11/22/2021**



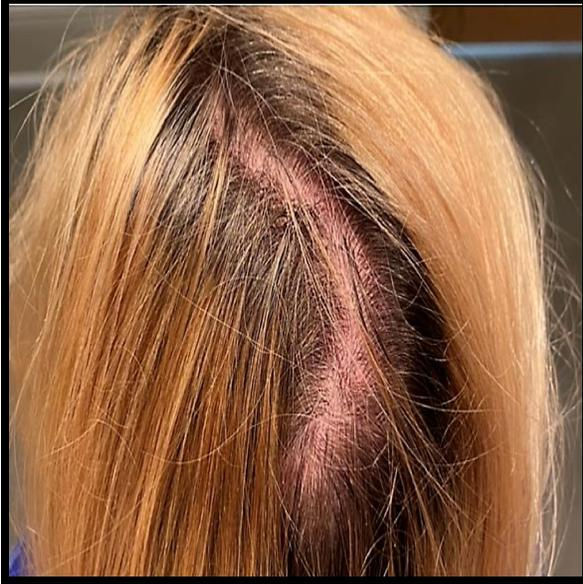

**7 Weeks After 2 Vitti-Pure Sessions**  
**01/10/2022**



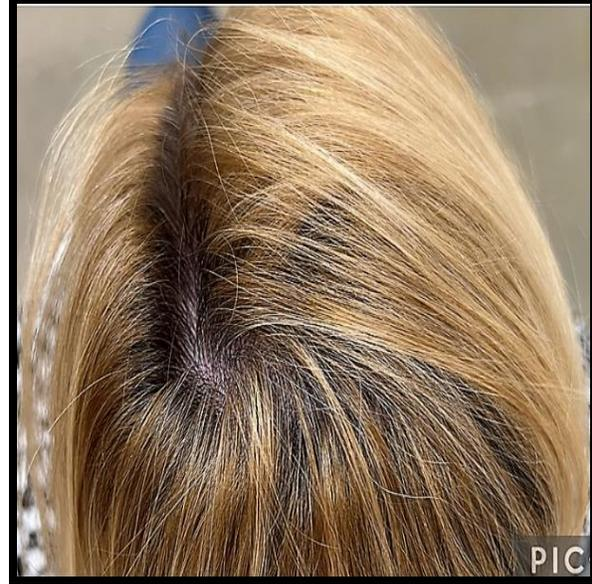

### Patient Bio

- Age: 50
- Sex: Female
- Race: Caucasian
- Diagnosis: Female Pattern Baldness

#### Additional Information:

- Previously failed intralesional Kenalog 6 consecutive months in 2019, after experiencing slow and gradual hair loss for several years it progressed to fast and furious shedding in 2019
- Patient previously received standard PRP protocol 3 times throughout 2021 with minimal results
- Patient was on Aldactone and Depo Shots throughout Vitti-Pure protocols